fungal and viral infection,urticaria

Common warts

Digitate warts

Flat warts

---

planter

corn

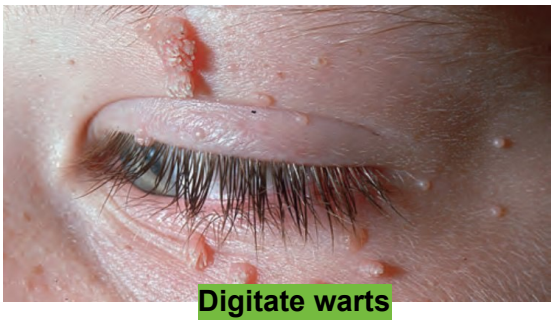

Digitate warts

---

molliscum contagiosum

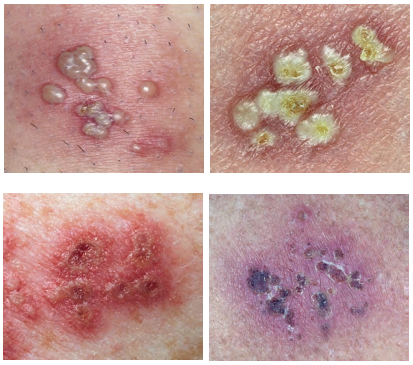

herpes simplex

herpetic whitlow

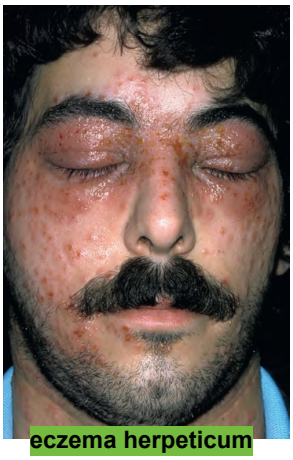

eczema herpeticum

Herpes simples

varcella (chicken pox)

herpes zoster

tinea pedis

Skin infection with dermatophytes

Tinea manium

---

tinea cruris

Fungal infection (candida)

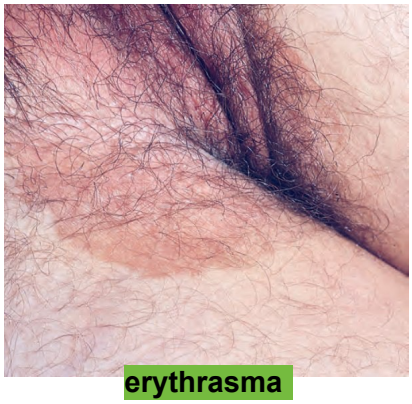

erythrasma

intertrigo with candidiasis

---

black dots

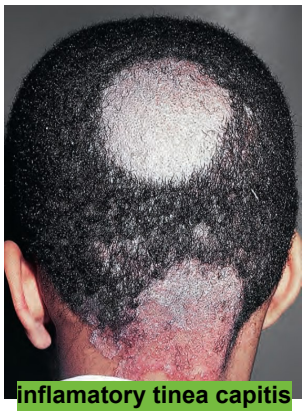

inflamatory tinea capitis

alopacia areata

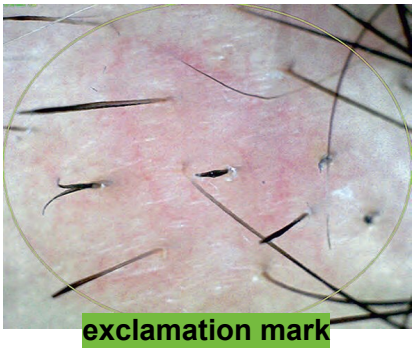

exclamation mark

Hall mark of alopacia areata

tinea versicolor

urticaria

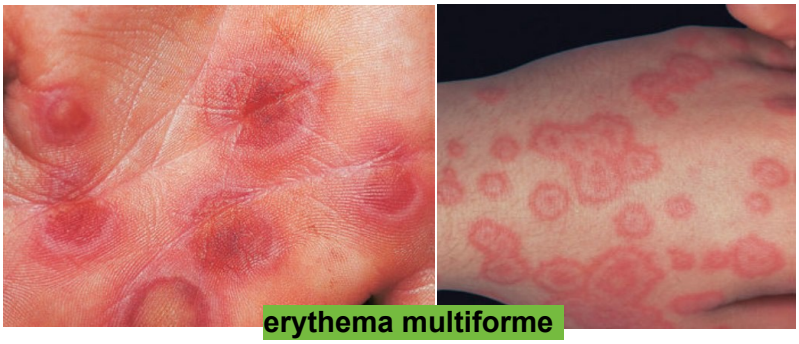

erythema multiforme

Plane (flat) warts

---

angioedema

H.zoster infection

Rx : Systemic acyclovir